# Intrapericardic surgical treatment of teratoma in infant

Tratamento cirúrgico de teratoma intrapericárdico em lactente

Marcelo Biscegli JATENE<sup>1</sup>, Décio ABUCHAIM<sup>2</sup>, Luciana MARTINS<sup>3</sup>, Miguel BARBERO-MARCIAL<sup>4</sup>

RBCCV 44205-960

Abstract

The intrapericardial cardiac tumors are rare; however, the clinical manifestations can be serious, even with symptoms of low debit or cardiogenic shock, depending on the localization of the tumor. We explore the case of a 3-month-old infant who presented with cardiogenic shock during the evolution, due to an intrapericardial tumor, compressing the right atrium and the superior vena cava. Indicated operation of urgency for resection of the tumoral mass, it presented adequate evolution up to 6 months of postoperative.

Descriptors: Cardiogenic shock. Infants. Heart neoplasms. Cardiac surgical procedures.

## Resumo

Os tumores cardíacos intrapericárdicos são pouco freqüentes, porém, as manifestações clínicas podem ser graves, até com sintomas de baixo débito ou choque cardiogênico, dependendo da localização do tumor. Relatamos o caso de um lactente com três meses de idade, que apresentou na evolução choque cardiogênico, em decorrência de um tumor intrapericárdico, comprimindo o átrio direito e a veia cava superior. Indicada operação de urgência para ressecção da massa tumoral, apresentou adequada evolução até seis meses de pós-operatório.

Descritores: Choque cardiogênico. Lactente. Neoplasias cardíacas. Procedimentos cirúrgicos cardíacos.

This study was carried out at Instituto do Coração (InCor) - Hospital das Clínicas - Medical School of the University of São Paulo, São Paulo, SP, Brazil.

Correspondence address: Marcelo Biscegli Jatene

Rua João Moura, 1535 - São Paulo - SP - Brasil - CEP. 05412-003 -

Tel. (11) 3069-5318.

E-mail: mbjatene@uol.com.br

<sup>1.</sup> Full Professor.

Pediatric Cardiovascular Surgeon – Instituto do Coração (InCor)

 Hospital das Clínicas - Medical School of the University of São Paulo.

Pediatric Cardiologist – Echocardiography Service - Instituto do Coração (InCor) - Hospital das Clínicas - Medical School of the University of São Paulo.

Titular Professor of Pediatric Cardiovascular Surgery – Director of the Pediatric Cardiovascular Surgery Unit – Instituto do Coração (InCor) – Hospital das Clínicas – Medical School of the University of São Paulo

# INTRODUCTION

Among the tumors that involve the heart and the mediastinum in newborns and infants, those with intrapericardial location are infrequent and, among them, the most common are pericardial cysts and teratomas. The pericardial cyst is rare, generally asymptomatic and without evidences in the clinical examination, and it can be suspected by chest radiography that shows cardiac area or mediastinum enlargement. In most patients, the intrapericardial teratoma is symptomatic during the early childhood. The most prominent symptom is severe respiratory insufficiency secondary to pulmonary compression, and it is caused by the pericardium, which is entirely distended due to the tumor and the effusion. In the case of symptoms induced by tumors, they are due to the compression of vascular structures, such as superior and inferior vena cava, pulmonary veins or pulmonary trunk. The aim of this study is to report the case of a child with cardiogenic shock presentation who needed urgent surgical treatment.

# CASE REPORT

Three-month-old infant presenting dyspnea since birth and low ponderal gain. Due to worsening of respiratory pattern, the patient arrived in the emergency room in serious condition, 10th percentile, presenting tachydyspnea and tachycardia. The patient was admitted to the hospital, and the physical examination evidenced normal arterial pressure, good peripheral perfusion and palpable pulses. A pulmonary auscultation showed sparse subcrepitant rales, and the cardiac auscultation showed muffled cardiac sound. The examination evidenced also hepatomegaly and palpable liver positioned to 3 or 4cm from the right costal margin. The chest radiography evidenced severe cardiac area enlargement (Figure 1). The electrocardiography showed decrease of the QRS complex voltage, and the echocardiography showed great intrapericardial mass on the right atrium and severe pericardial effusion, with signs of restriction, beyond pericardial effusion (Figure 2).

The patient received puncture guided by echocardiography, which removed 30ml of serousanguineous liquid without complications. Control echocardiography was performed 12 hours after puncture, which showed moderate volume of pericardial effusion with signs of systolic restriction. The patient had rapid clinical worsening and presented cardiogenic shock, and was sent to operating room, in which, after monitoring, median sternotomy and immediate improvement of the hemodynamic parameters were performed. A median pericardiotomy was also performed, in which a well shaped, whitish tumoral mass compressing the right atrium and the

superior vena cava was identified, with moderate quantity of pericardial liquid with serosanguineous aspect. The mass was adhered by slim pedicle to the anterior face of the ascending aorta (Figure 3). A resection of this mass was performed. There was good immediate postoperative evolution. The tumoral mass presented approximate diameter of 4 to 4.5cm, and was sent to anatomicopathological study, which revealed that it was intrapericardial teratoma.

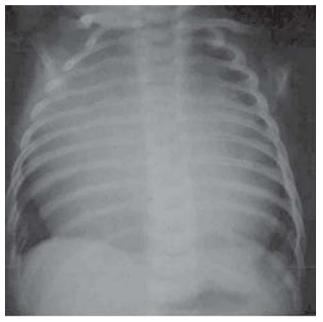

Fig. 1 – Chest radiography showing accentuated cardiac area enlargement.

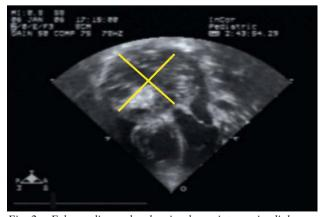

Fig. 2 – Echocardiography showing large intrapericadial mass delimited by yellow lines

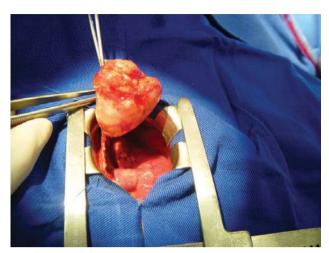

Fig. 3 – Tumoral mass after resection

The child presented good evolution and was discharged from hospital without cardiac medications. Currently, six months after operation, the patient has been presenting good weight and height development\_without symptoms of cardiac origin.

# DISCUSSION

Teratomas are neoplasms that originate from pluripotent cells with uncertain incidence and without gender predominance, being more frequent in newborns and young infants [2]. When they are diagnosed in the neonatal period, the therapeutic option is the surgical excision. The complete resection of the teratomas provides good diagnostic, representing the only curative treatment. The surgical procedure is needed because the compression can affect the adjacent tissues. Additionally, the mediastinal tumors may present malignant transformation [3]. According to Miana et. al. [4], primary cardiac tumors are rare, and the great majority are benign and easily diagnosed; however, a yearly echocardiographic follow-up is recommended in order to potentially detect rare cases of recurrence. Authors, such as Cangemi et. al. [5], Heirigs and Mooss [6], suggested that the conservative treatment must be adopted in cases of asymptomatic patients with frequent clinical follow-up with the use of routine complementary

In this present study, the treatment sequence was similar; however, after pericardium opening, hemorrhagic fluid was not identified, suggesting a rapid progression of effusion, probably related to the compression of cardiac structures, or even improper effusion drainage after puncture. Patel et. al. [7] considered that the best noninvasive diagnostic method is the echocardiogram, because it distinguishes the lesion from vascular structures, shows the relation among structures, and follows the cyst's growth. Every diagnosis performed in our case was shown through echocardiography, which plays an important role in the cardiac tumor evaluation and its intracardiac relations [8]. This procedure could also show signs of systolic restriction. The immediate surgical procedure was a significant factor in the tumor resection and complete relief of symptoms.

We can conclude that the puncture guided by echocardiography can relieve a cardiogenic shock presentation caused by an intrapericardial tumor, although the surgical procedure is an effective way in the definitive cure in such cases.

# REFERENCES

- Ribeiro PJF, Amaral FTV, Évora PRB, Vicente WVA. Teratoma intrapericárdico. Relato de caso e revisão da literatura. Arq Bras Cardiol. 1996;66(6):361-4.
- Moraes CR, Mattos S, Rodrigues JV, Santos CL, Gomes CA, Tenório E. Diagnóstico e tratamento cirúrgico do teratoma intrapericárdico. Rev Bras Cir Cardiovasc. 1996;11(1):44-7.
- Santos PC, Maia CP, Pereira JCP, Oliveira TCA. Teratoma gigante de mediastino: achado cirúrgico pós-trauma torácico. Rev Bras Cir Cardiovasc. 2007;22(2):252-4.
- Miana AA, Passos PHC, Whitaker JF, Loures JBL, Pimentel RC, Muniz AJ, et al. Tumores cardíacos: 10 anos de experiência. Rev Bras Cir Cardiovasc. 1997;12(1):46-51.
- Cangemi V, Volpino P, Gualdi G, Polettini E, Frati R, Cangemi B, et al. Pericardial cysts of the mediastinum. J Cardiovasc Surg. 1999;40(6):909-13.
- 6. Heirigs R, Mooss A. Images in cardiology: pericardial cyst. Clin Cardiol. 2004;27(9):507.
- 7. Patel J, Park C, Michaels J, Rosen S, Kort S. Pericardial cyst: case reports and a literature review. Echocardiography. 2004;21(3):269-72.
- 8. Lima PRL, Crotti PLR. Tumores cardíacos malignos. Rev Bras Cir Cardiovasc. 2004;19(1):64-73.